## PROVA PRATICA N.1

## CASO 1

Maschio 28 anni,  
neof ormazione testicolo di cm 2



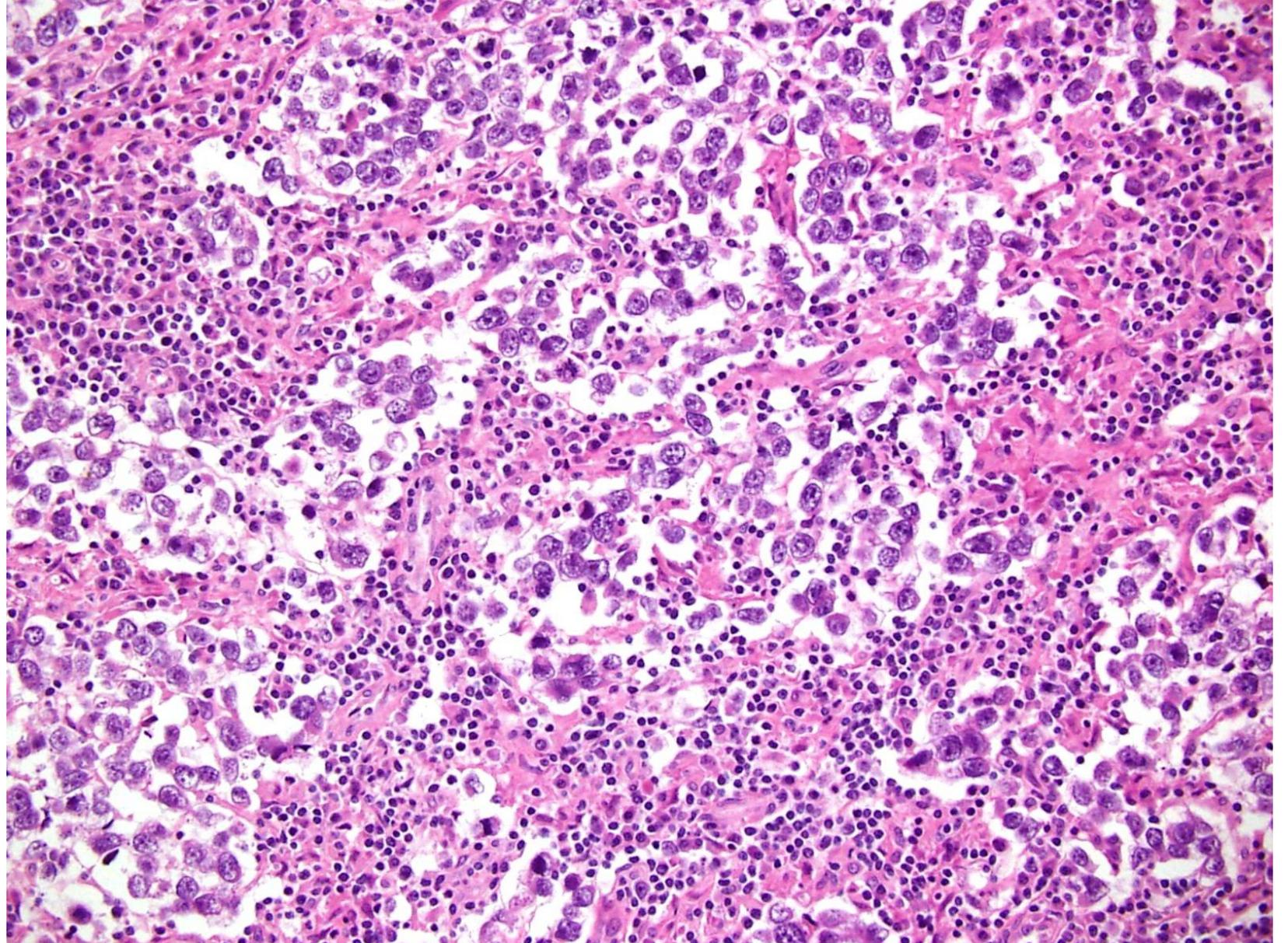

## CASO 2

Femmina di 52 anni  
mCA++ estese per 1 cm  
al QSE dx



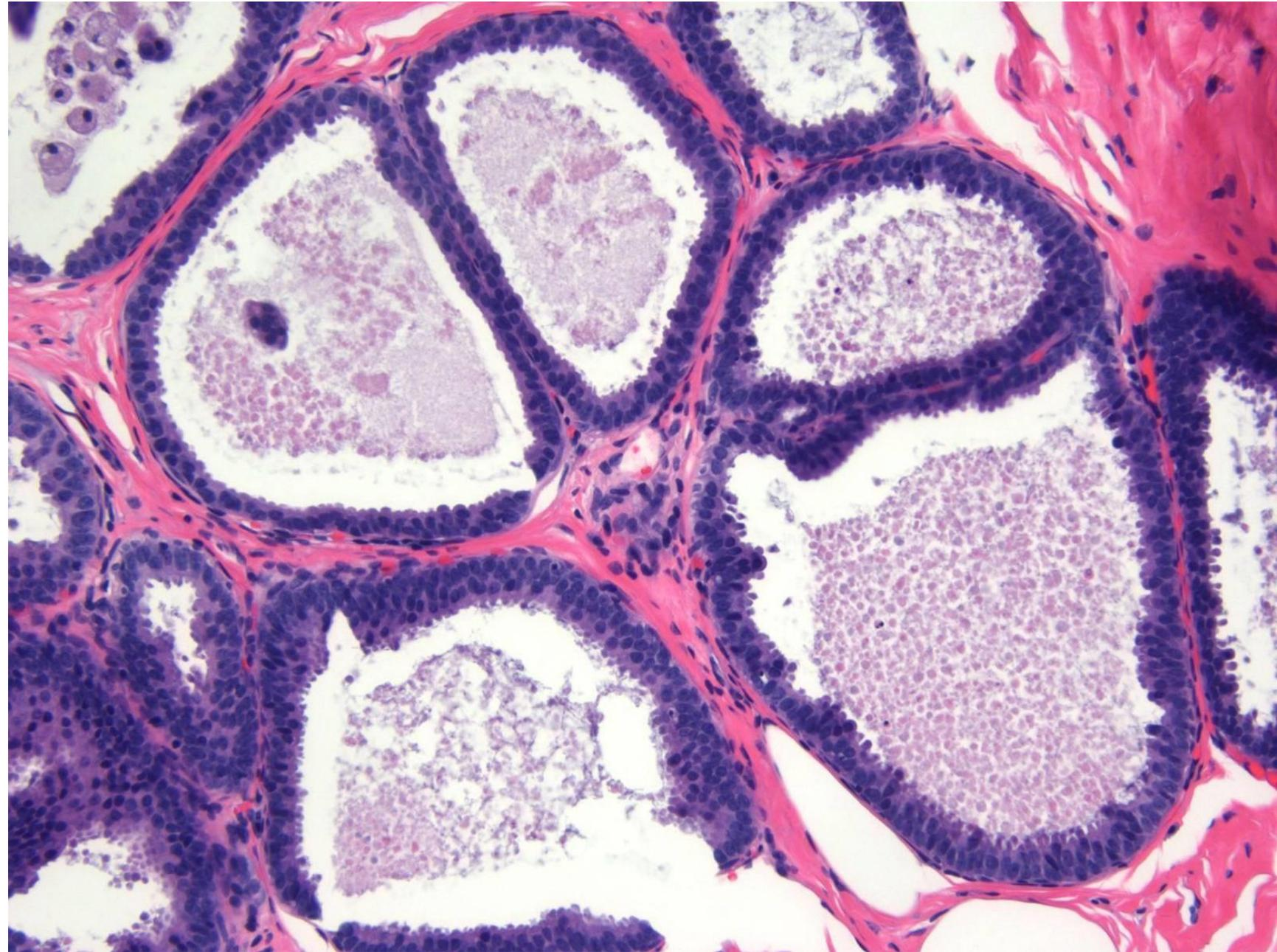

**CASO 3**

Ghiandola salivare minore:  
Nodulo di cm 1



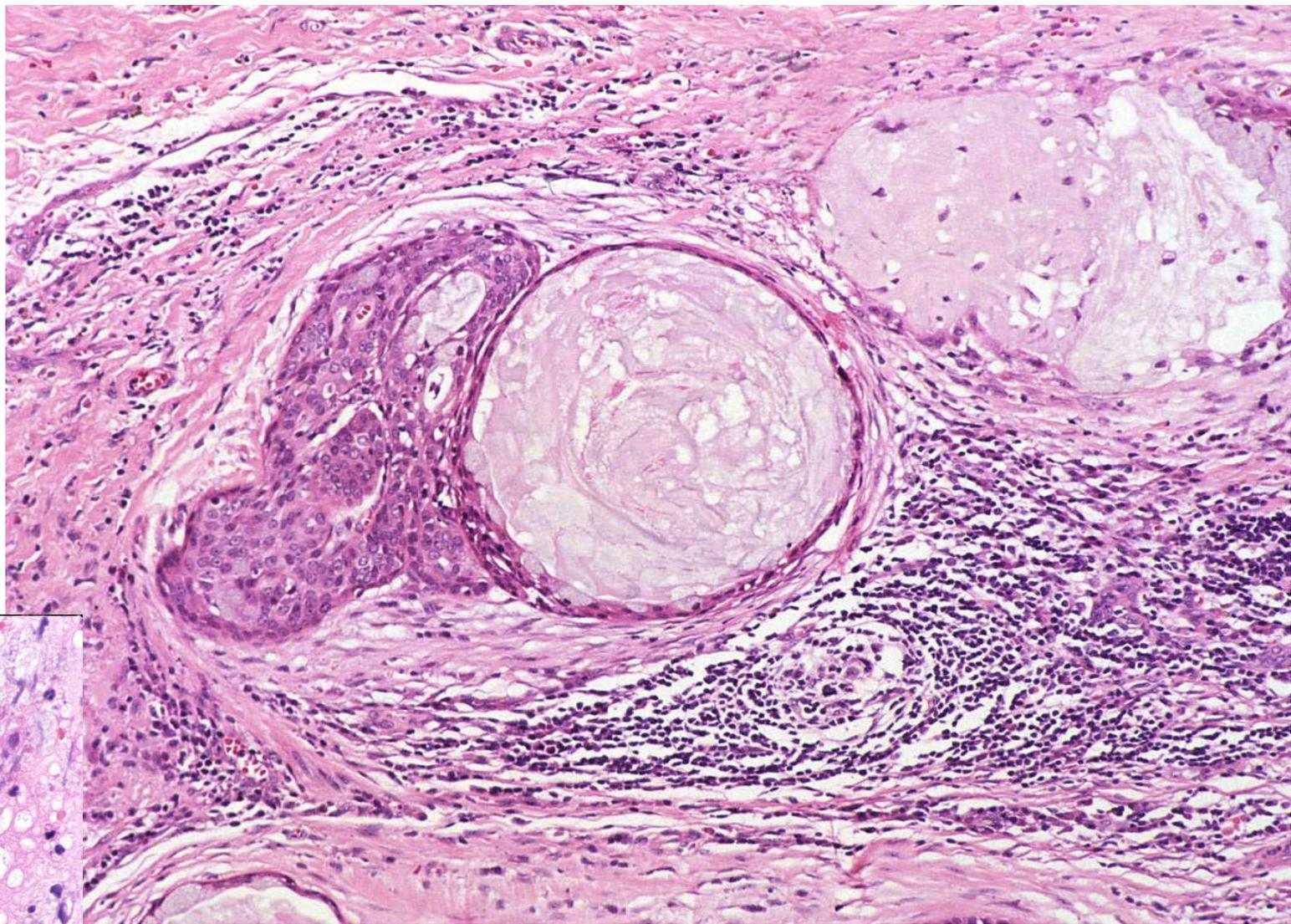

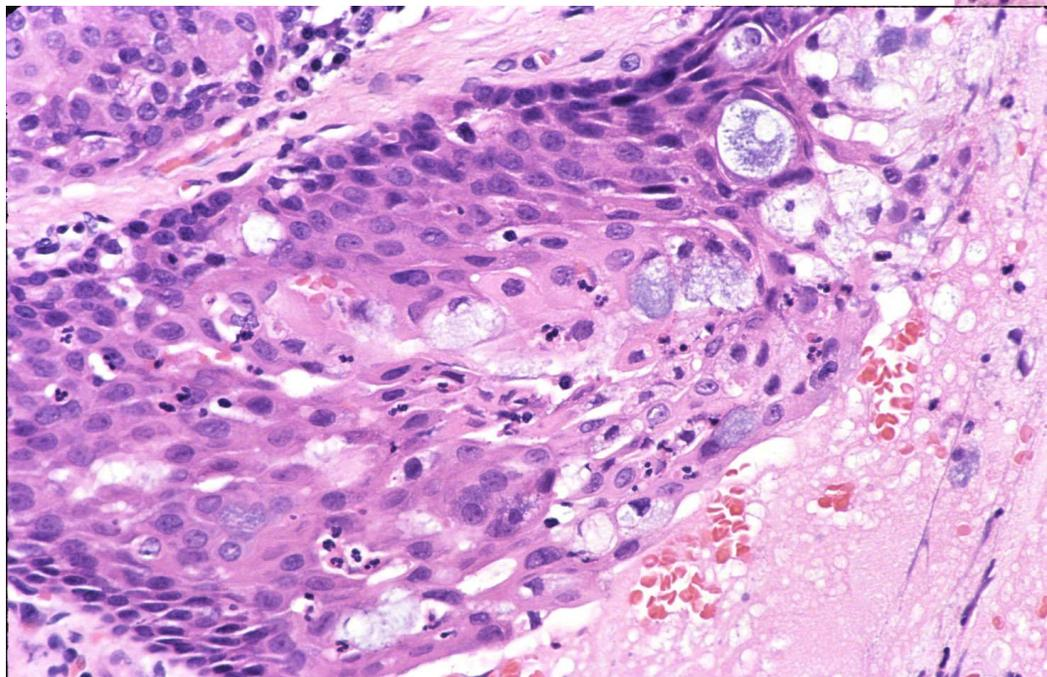

#### CASO 4

Femmina di 72 anni

Area irregolarmente addensata  
della testa pancreatica



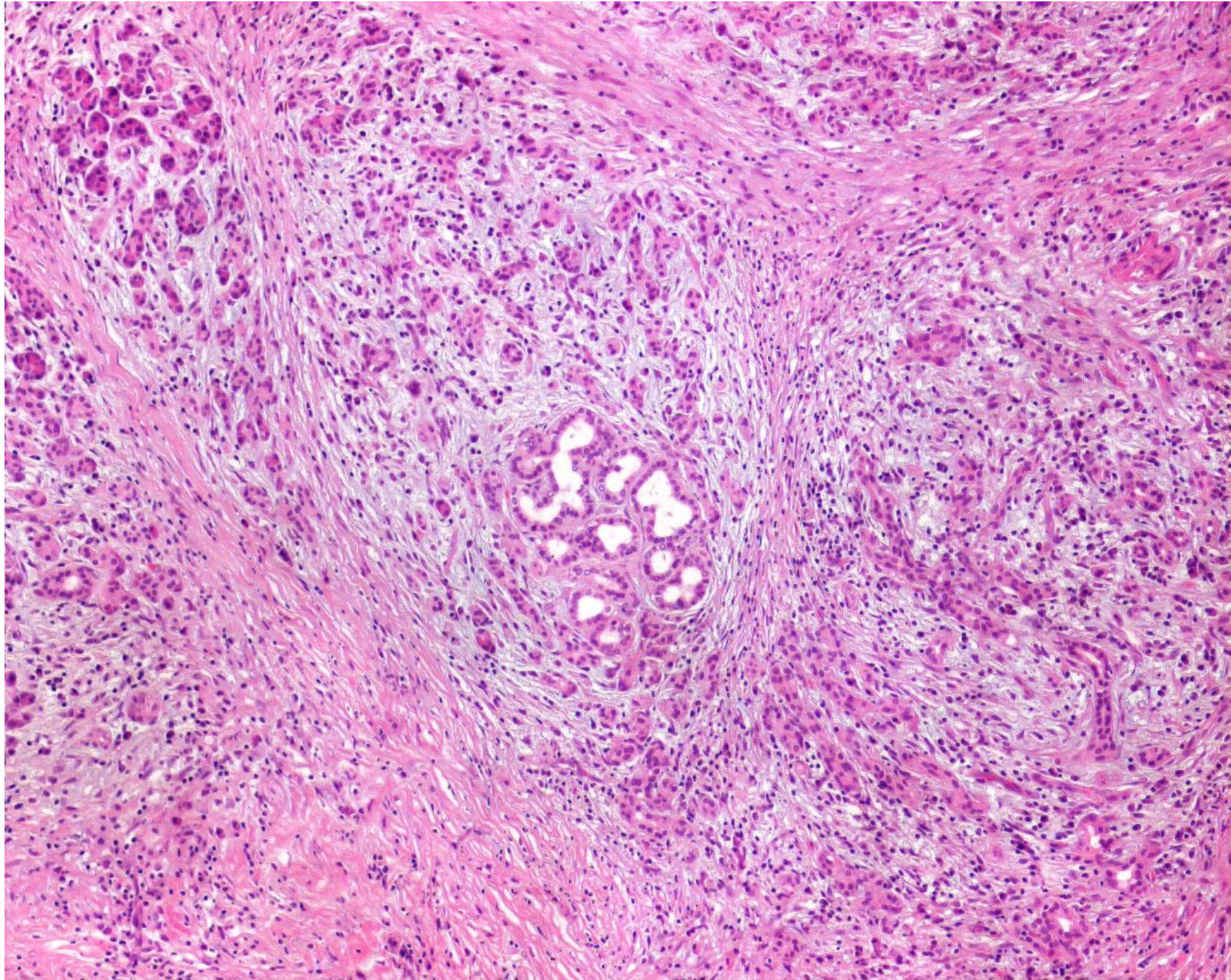

**CASO 5**

Maschio di 75 aa  
Liquido ascitico

